STEP 9 GENITAL EXAMINATION – FEMALES☐ N/A**Follow instructions on Envelopes 8A - 9E for Evidence Collection.**

In General, if within 120 hours of assault or as indicated by patient narrative:

1. Examine the inner thighs, external genitalia and perineal area for foreign materials. Use magnification as needed.
2. Collect foreign materials/debris. (Envelope 8A)
3. Collect pubic hair combings as needed. (Envelope 9A)
4. Swab visible stains/secretions, additional fluorescent areas, and areas indicated by patient for suspect saliva/semen using two swabs/area. (Envelope 8B, 9D)
5. Examine the inner thighs, external genitalia, and perineal area for injury. Document on diagrams and/or by photography.
6. Collect external genitals swabs. (Envelope 9B)
7. Examine the vagina and cervix for injury.
Speculum insertion? ☐ No ☐ Yes ☐ Not Indicated ☐ Declined
Lubricant used for speculum insertion? ☐ No ☐ Yes
If yes, what brand? _____
8. Collect tampon/intravaginal object. (See Envelope 9C) ☐ No ☐ Yes ☐ N/A
9. Collect four swabs from the vagina/cervix. If there was a previous sex partner in the week before the assault (and that sex partner is different than the assailant), collect two swabs from the vagina and two swabs from the cervix. Box the sets separately and label appropriately. (Envelope 9C)
10. Examine the buttocks, perianal skin and anal folds for injury/materials. Document on diagrams/forms.
11. Consider an anoscopic exam if rectal injury is suspected or if there is any sign of rectal bleeding.
Anoscope insertion? ☐ No ☐ Yes ☐ Not Indicated ☐ Declined
Lubricant used for anoscope insertion? ☐ No ☐ Yes
If yes, what brand? _____
12. Within 72 hours of assault, collect two rectal and/or perianal swabs (if indicated). (Envelope 9E)

Describe any injuries or abnormalities noted on diagrams:

Patient Identification Label**Diagram D**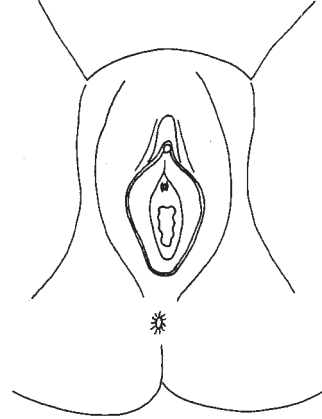 **Diagram E**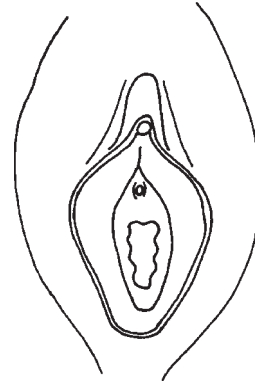 **Diagram F**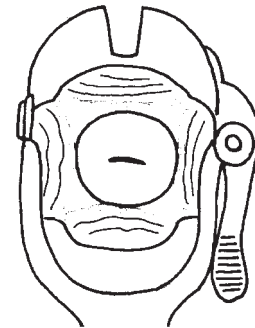 **Diagram G**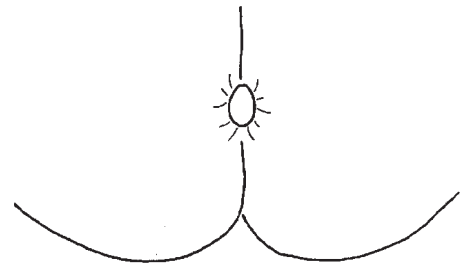 **RECORD ALL SPECIMENS COLLECTED ON STEP 11 FORM**